

See discussions, stats, and author profiles for this publication at: <https://www.researchgate.net/publication/335445625>

A New Method for Cartilage Evaluation in Femoroacetabular Impingement Using Quantitative T2 Magnetic Resonance Imaging: Preliminary Validation against Arthroscopic Findings

Article in *Cartilage* · August 2019

DOI: 10.1177/1947603519870852

CITATIONS

13

READS

210

6 authors, including:



Noam Ben-Eliezer

Tel Aviv University

42 PUBLICATIONS 626 CITATIONS

SEE PROFILE



Jose Raya

NYU Langone Medical Center

88 PUBLICATIONS 2,405 CITATIONS

SEE PROFILE



Daniel Sodickson

New York University

328 PUBLICATIONS 15,648 CITATIONS

SEE PROFILE



Riccardo Lattanzi

New York University

107 PUBLICATIONS 2,208 CITATIONS

SEE PROFILE

Some of the authors of this publication are also working on these related projects:



Full Article [View project](#)



Diffuson MRI Assessment of Breast Cancer [View project](#)

A New Method for Cartilage Evaluation in Femoroacetabular Impingement Using Quantitative T2 Magnetic Resonance Imaging: Preliminary Validation against Arthroscopic Findings

CARTILAGE

1–9

© The Author(s) 2019

Article reuse guidelines:

sagepub.com/journals-permissions

DOI: 10.1177/1947603519870852

journals.sagepub.com/home/CAR



Noam Ben-Eliezer¹, José G. Raya^{1,2}, James S. Babb¹, Thomas Youm³, Daniel K. Sodickson^{1,2}, and Riccardo Lattanzi^{1,2} 

Abstract

Objective. The outcome of arthroscopic treatment for femoroacetabular impingement (FAI) depends on the preoperative status of the hip cartilage. Quantitative T2 can detect early biochemical cartilage changes, but its routine implementation is challenging. Furthermore, intrinsic T2 variability between patients makes it difficult to define a threshold to identify cartilage lesions. To address this, we propose a normalized T2-index as a new method to evaluate cartilage in FAI. **Design.** We retrospectively analyzed magnetic resonance imaging (MRI) data of 18 FAI patients with arthroscopically confirmed cartilage defects. Cartilage T2 maps were reconstructed from multi-spin-echo 3-T data using the echo-modulation-curve (EMC) model-based technique. The central femoral cartilage, assumed healthy in early-stage FAI, was used as the normalization reference to define a T2-index. We investigated the ability of the T2-index to detect surgically confirmed cartilage lesions. **Results.** The average T2-index was 1.14 ± 0.1 and 1.13 ± 0.1 for 2 separated segmentations. Using T2-index >1 as the threshold for damaged cartilage, accuracy was 88% and 100% for the 2 segmentations. We found moderate intraobserver repeatability, although separate segmentations yielded comparable accuracy. Damaged cartilage could not be identified using nonnormalized average T2 values. **Conclusions.** This preliminary study confirms the importance of normalizing T2 values to account for interpatient variability and suggests that the T2-index is a promising biomarker for the detection of cartilage lesions in FAI. Future work is needed to confirm that combining T2-index with morphologic MRI and other quantitative biomarkers could improve cartilage assessment in FAI.

Keywords

FAI, quantitative MRI, T2-mapping, articular cartilage, T2-index

Introduction

Femoroacetabular impingement (FAI) is a disorder of the hip joint in which bony abnormalities cause repetitive contact between the acetabular rim and the proximal femur, which eventually leads to damage of the articular cartilage and labrum.^{1,2} Early diagnosis is critical to the success of joint-preserving surgeries, which can prevent further cartilage degeneration and reduce the risk of developing hip osteoarthritis (OA).^{3–5} Magnetic resonance imaging (MRI) and MR arthrography have limited accuracy in detecting morphologic changes in cartilage^{6,7} and are not sensitive to damage at a biochemical level, which may be present despite normal cartilage appearance. Quantitative MRI parameters, such as dGEMRIC (delayed gadolinium-enhanced MRI of cartilage),^{8–10} $T_{1\rho}$,^{11–13} T2, and T2*,^{14–19} can probe biochemical changes in the cartilage to improve preoperative assessment.

While T2, which is a biomarker for changes in cartilage hydration and collagen architecture, has been employed for hip cartilage evaluation,^{18–20} it has not yet been adopted in clinical protocols. The main reason is that T2-mapping techniques that are rapid enough for clinical use typically

¹Center for Advanced Imaging Innovation and Research (CAI2R) and Bernard and Irene Schwartz Center for Biomedical Imaging, Department of Radiology, New York University School of Medicine, New York, NY, USA

²The Sackler Institute of Graduate Biomedical Sciences, New York University School of Medicine, New York, NY, USA

³Department of Orthopedic Surgery, New York University Hospital for Joint Diseases, New York, NY, USA

Corresponding Author:

Riccardo Lattanzi, The Bernard and Irene Schwartz Center for Biomedical Imaging, New York University Langone Health, 660 First Avenue Room 203, New York, NY 10016, USA.

Email: riccardo.lattanzi@nyumc.org

have other limitations. For example, techniques based on fitting multi-spin-echo (MSE) data to an exponential model are hampered by stimulated and indirect echoes, which cause the signal evolution to deviate significantly from the assumed theoretical T2 exponential decay. Various approaches have been proposed to improve the estimation of T2. Some methods rely on the extended phase graph formalism²¹ to trace the coherence pathways of all stimulated echoes in MSE protocols^{22,23} and incorporate them into numerical optimization algorithms.²⁴ Other methods employ a short TR (repetition time) single spin-echo (SE) pulse sequence to avoid stimulated and indirect echoes altogether,²⁵ or extract T2 values from non-SE-based protocols that trade off T2 encoding quality for a simpler signal model.^{26,27} More recently, MR fingerprinting has been proposed for rapid extraction of multiple tissue parameters, including T2, based on matching voxel-by-voxel the signal evolution along a series of highly undersampled images to a precalculated dictionary.²⁸ In this work, we employed the echo-modulation-curve (EMC) algorithm,²⁹ which is also a model-based technique and quantifies T2 by matching experimental MSE data to a precalculated dictionary of signal decay curves. The EMC dictionary is created by meticulously tracing all the coherence pathways of an MSE protocol using Bloch simulations, enabling the extraction of accurate and reproducible T2 values.

Another reason that has prevented quantitative T2 to be adopted in routine cartilage imaging protocols is that it is still unclear how to best interpret T2 values in order to affect clinical decisions. In fact, while model-based T2-mapping techniques can provide reliable parameter estimation,^{29,30} it remains difficult to define a suitable threshold to identify cartilage damage, due to intrinsic variability in T2 between patients. The first aim of this work was to address such variability by introducing a normalized T2-index for the assessment of articular cartilage in FAI. The second aim was to perform a preliminary validation of the diagnostic utility of the T2-index using arthroscopically confirmed cartilage lesions as the reference.

Patients and Methods

Study Population

This study was approved by the local ethics committee. We retrospectively reviewed MRI data of 85 hips in 79 patients (age 32.3 ± 15.2 years) who were referred for MR arthrography after complaining of hip pain. The MRI data were consecutively acquired between May 2009 and October 2014 with a protocol that included a T2 map of the hip cartilage. We excluded patients with hip dysplasia and unusable T2 maps due to imaging artifacts. We included only patients ($n = 21$) who underwent hip arthroscopic surgery at our institution after being diagnosed with symptomatic

FAI based on clinical examination and morphologic MRI findings. Of those, we included only patients who were injected intravenously with a gadolinium-based contrast agent for indirect MR arthrography. As a result, the study population consisted of 18 hips in 18 patients (7 males, 11 females) of age 37.9 ± 12.5 years.

MRI Acquisitions

Patients were injected intravenously with gadopentetate dimeglumine (Gd-DTPA²⁻, Magnevist, Bayer Healthcare) for indirect MR arthrography, following a screening for risk of nephrogenic systemic fibrosis that was conducted using a questionnaire before the MRI exam. Scans were performed on a 3-T whole-body MR system (Siemens Healthineers, Erlangen, Germany). The combination of a spine coil array and a flexible many-elements torso coil array, wrapped around the hip of interest, was used for MR signal acquisition. T2-mapping was performed using a product MSE pulse-sequence (0.59×0.53 mm² in-plane resolution, 4 mm slice thickness, TR = 4000 ms, echo spacing = 11 ms, echo train length = 8, acquisition bandwidth = 454 Hz/pixel). Because of scan time limitations, the MSE data were acquired only for one radial section of the hip,³¹ cutting through the anterior-superior cartilage region³² (**Fig. 1**), where cartilage lesions are common in FAI.¹ In particular, axial oblique and coronal localizer images were obtained, and the plane of section was adjusted so that it went through the edge of the acetabular rim on both localizer images (**Fig. 1a** and **b**). The resultant clock face image (**Fig. 1c**), which was obtained in the plane of the acetabular opening, served as the localizer image on which the radial section was prescribed. **Figure 1d** and **e** shows the location of the anterior-superior radial section used for T2-mapping, which corresponds to 1:30 clock position in the clock-face centered anatomic reference.^{31,32}

Arthroscopic Findings

All patients underwent hip arthroscopy at our institution after being diagnosed with symptomatic FAI based on clinical examination and radiologic findings. None of these patients had hip dysplasia. Surgeries were performed by orthopedic surgeons having 3 to 20 years of clinical experience and 3 to 5 years of hip arthroscopic experience. Procedures consisted of routine hip arthroscopy of the central and peripheral compartments using the anterior-lateral, posterior-lateral, anterior, and modified anterior portals with the patient in supine position. All acetabular cartilage surfaces were probed and evaluated for any signs of damage. All full-thickness chondral delamination lesions were resected back to determine the extent of the damage. Acetabular cartilage defects were identified in all patients and documented in the surgical report according to their

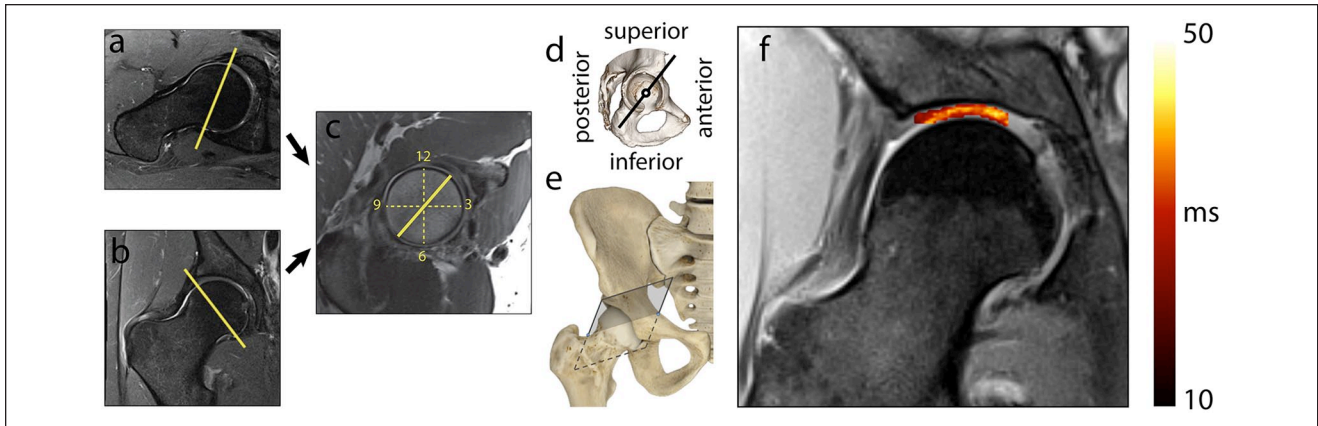

Figure 1. Slice orientation used for T2-mapping. A clock face image (c) was obtained from true axial (a) and coronal views (b) of the hip. Multi-spin-echo (MSE) data were acquired for a radial section at the 1:30 clock location, corresponding to the anterior-superior (AS) region of the hip cartilage (d, e). A representative cartilage T2 map was segmented and superimposed to the corresponding proton-density image (f).

location. Chondral delamination was reported for 15 cases out of the 18 included in this study. Of the remaining three hips, in one case an Outerbridge grade II acetabular cartilage defect in the absence of delamination was reported, whereas for 2 cases the presence or absence of delamination was not explicitly mentioned and Outerbridge grade II and III cartilage defects in acetabulum were reported.

Generation of T2 Maps

T2 maps were generated using the EMC algorithm,²⁹ which was programmed in-house using Matlab (The MathWorks Inc., Natick, MA), with some functions written in C++.³³ In particular, a dictionary was computed by repeating Bloch simulations of the prospective MSE protocol for a range of T2 relaxation values and transmit-field (B_1^+) inhomogeneity levels ($T2 = 1 \dots 1000$ ms, $B_1^+ = 50\% \dots 130\%$). This produced a database of signal decay curves, each associated with a unique (B_1^+ , T2) value pair. The experimental MSE signal decay curve at each voxel was then matched to a simulated curve in the dictionary, yielding a unique T2 value. Proton density (PD) maps were subsequently calculated by extrapolating the image from the first echo time back to time $t = 0$ seconds, based on the estimated T2 values and the fact that purely exponential decay takes place between spin excitation and the first TE. More details are available in the appendix.

Postprocessing of T2 Maps

Three regions-of-interest (ROIs) were marked on the PD map of each hip (Fig. 2), using in-house software.³⁴ Two ROIs were drawn over the anterior-superior weightbearing region, extending from the chondrolabral junction to

approximately the fovea and including either both femoral and acetabular cartilage (ALL), or only the acetabular cartilage (ACT). A third ROI (FEM) was drawn more medially, over the central portion of the femoral cartilage, which can generally be assumed to be healthy in early-stage FAI.^{1,2} Segmentations were performed using the PD maps as the reference to identify the border between acetabular and femoral cartilage. Voxels that appeared to cross the cartilage-bone interface were excluded from the segmentations to avoid partial volume artifacts. Mean and standard deviation (SD) of T2 values within the ROIs were calculated for all subjects. Outlier values, representing unphysical T2 values, were excluded from the calculations using Chauvenet's criterion with a 2 standard deviation threshold.³⁵

Cartilage Evaluation Using T2

We defined a normalized T2-index as the ratio between the mean T2 values within the ACT and FEM ROIs (Fig. 2), in order to remove the effect of interpatient variability. In fact, previous work has shown that the central region of the femoral cartilage can be effectively used as an internal reference to normalize parametric maps.^{10,36} Since T2 is expected to be higher in abnormal cartilage,¹¹ we hypothesized that the T2-index could improve discrimination of damaged ($T2\text{-index} > 1$) cartilage. Arthroscopic findings were used as ground truth for assessing the capability of the T2-index, and the mean T2 in the weightbearing portion of the cartilage, to detect cartilage lesions. Because of the limited data available, all types of cartilage lesions were grouped in a single "lesion" category. The same reader repeated the segmentations after 10 days to assess repeatability. The 18 radial sections were de-identified and presented in random order to the reader.

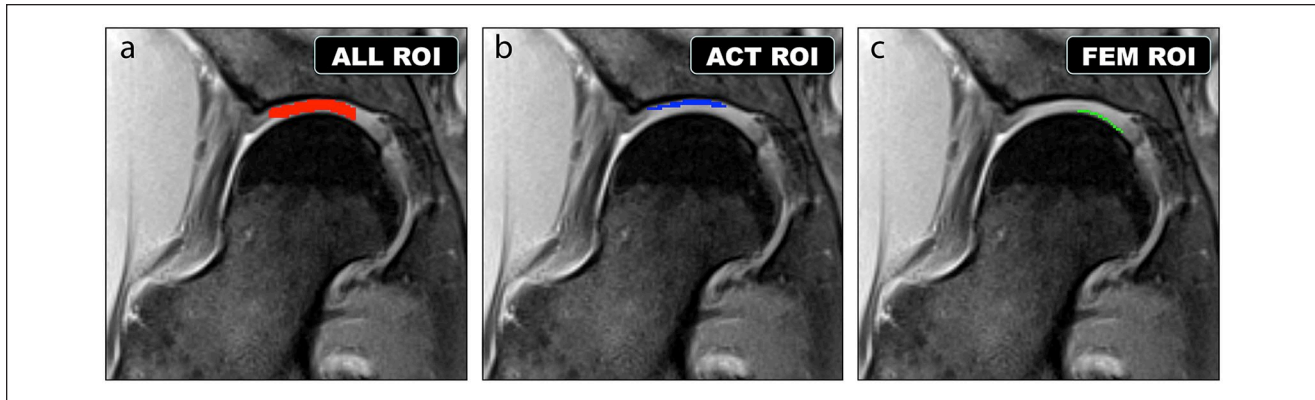

Figure 2. The 3 regions of interest (ROIs) for which average T2 values were extracted, shown on a representative anterior-superior (AS) radial section. (a) ROI #1 (ALL) covered both the femoral and acetabular cartilage in the weightbearing region, extending from the chondrolabral junction to approximately the fovea. (b) ROI #2 (ACT) included only the acetabular portion of ALL. (c) ROI #3 (FEM) was delineated over the central region of the femoral cartilage, which is typically healthy in early-stage femoroacetabular impingement (FAI).

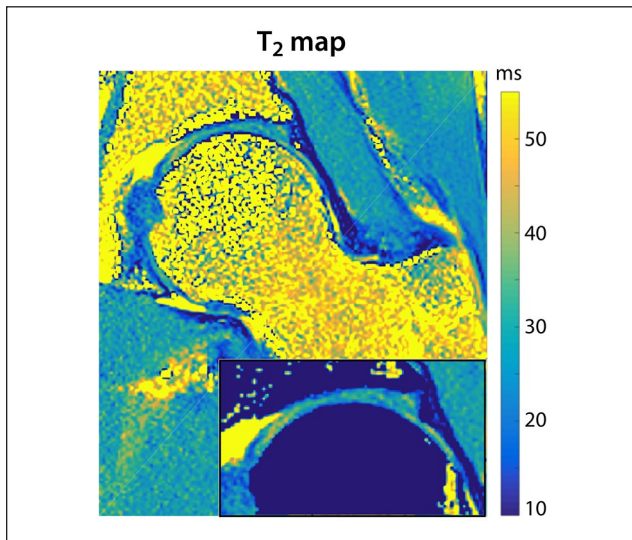

Figure 3. A T2 map generated with the echo-modulation-curve (EMC) algorithm for a representative radial hip slice. The bone tissue was masked out in the zoomed inset at the bottom of the map to show the delineation of cartilage contours and layers.

Results

Figure 3 shows a T2 map calculated with the EMC algorithm for a representative hip. One or more lesions were arthroscopically reported in the anterior-superior region of the hip articular cartilage for all 18 patients. **Table 1** compares the average among all patients of the mean T2 in the 3 ROIs, the T2-index, and the ratio of the mean T2 values in the ACT and ALL ROIs, for the 2 segmentation sessions. **Figure 4** shows the mean T2 in the 3 ROIs for each patient. The repeatability coefficient (CR),³⁷ which quantifies the absolute reliability between the 2 segmentation sessions,

was 2.5 ms, 4.7 ms, and 4.7 ms, for ALL, ACT, and FEM ROIs, respectively. This corresponds to moderate intraobserver reproducibility for the segmentation of the acetabular and femoral ROIs. Nevertheless, **Figure 5b** shows that in all cases but 2, the T2-index was greater than 1, suggesting that the capability to identify damaged cartilage (T2-index >1) could be minimally affected by the reproducibility of the segmentation. The dynamic range for the T2-index was larger than for the normalized ACT/ALL index, whose distribution was symmetrically clustered around the value 1 (**Fig. 5a**).

Discussion

This work introduced a normalized T2-index as a possible biomarker for cartilage lesions in FAI. Assuming T2-index >1 as the threshold to identify cartilage defects, we found 88% and 100% accuracy in detecting arthroscopically confirmed cartilage lesions for 2 repeated segmentation of 18 hips. Our results also confirmed the importance of normalizing T2 values to remove any interpretation bias due to interpatient variability.

The intrinsic variability in T2 values between patients could mimic differences between normal and damaged cartilage. Thus, it may be difficult to find a threshold to discriminate cartilage lesions using non-normalized T2 values, even if they are accurate and reproducible. In fact, **Figure 4** shows that it is not possible to identify a threshold on the segmented T2 values that would detect acetabular cartilage defects, while simultaneously confirming the femoral cartilage as healthy. Previous work has also shown that mean T2 values did not produce statistically significant discrimination between patients with and without cartilage lesions. For example, Wyatt *et al.*¹³ found no significant difference

Table 1. Average Cartilage T2 in the 3 Segmented ROIs and Normalized Metrics for Both Segmentation Sessions.

	ALL ROI (ms)	ACT ROI (ms)	FEM ROI (ms)	ACT/ALL	ACT/FEM (T ₂ -Index)
Segmentation 1	38.4 ± 3	38.9 ± 4	34.4 ± 3	1.01 ± 0.05	1.14 ± 0.1
Segmentation 2	37.8 ± 3	37.2 ± 4	33.0 ± 4	0.99 ± 0.06	1.13 ± 0.1

ROI = region of interest; ALL = femoral and acetabular cartilage; ACT = only the acetabular cartilage; FEM = femoral cartilage.

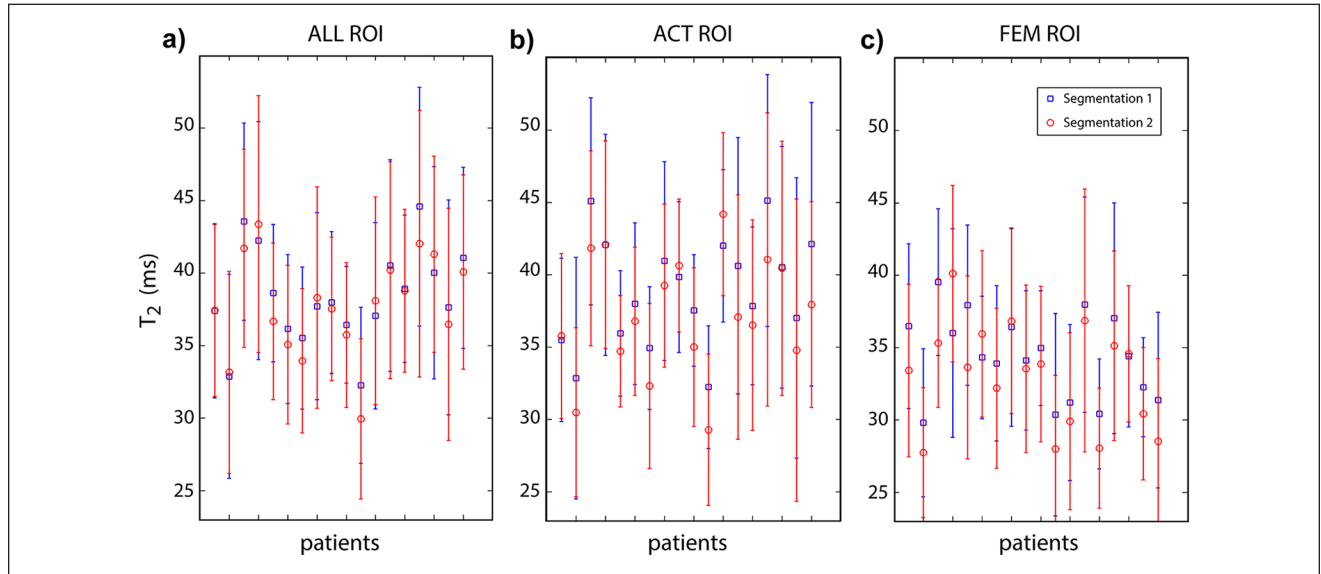

Figure 4. Distribution of T2 values in the segmented regions of interest (ROIs). The mean T2 in a region of interest including both femoral and acetabular cartilage (a), acetabular cartilage only (b), and the central portion of the femoral cartilage (c) is plotted for every patient. Error bars show the standard deviation. Results are shown in different colors for the 2 segmentation sessions.

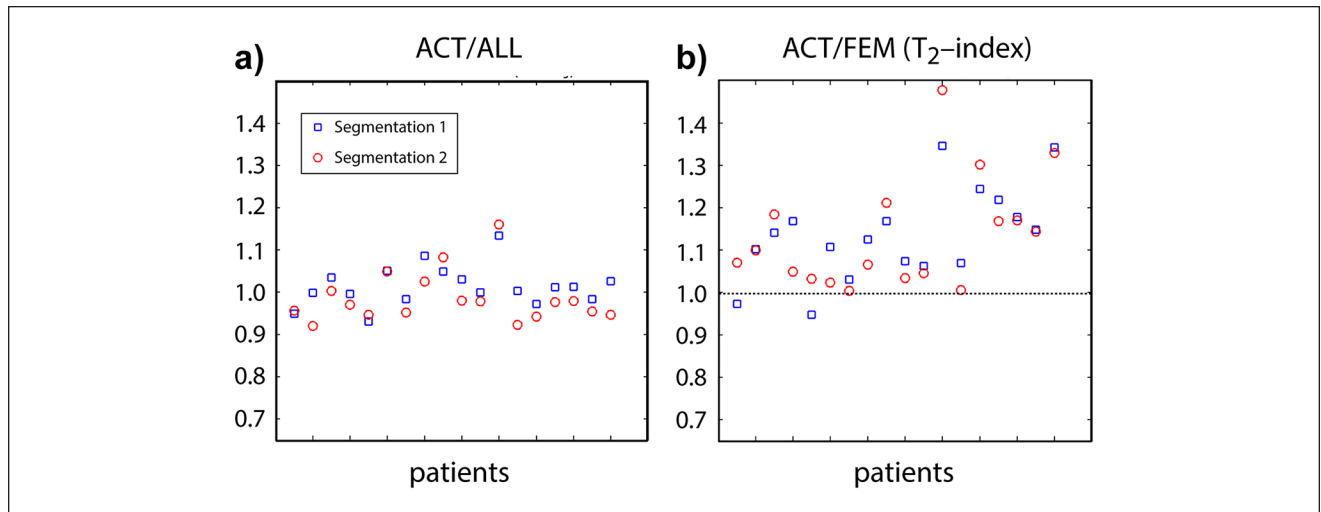

Figure 5. Scatterplots of normalized T2 values. The normalized index obtained as the ratio of the mean T2 values in the acetabular cartilage and in the full cartilage region of interest (ROI) (a) is compared with the T2-index (b) for all patients. Using T2-index > 1 (dashed line) as the threshold, cartilage defects are correctly identified in all but two cases. An intuitive threshold is not readily identifiable with the other normalization approach.

in cartilage T2 between healthy controls ($n = 10$) and FAI patients ($n = 12$). Ferro *et al.*³⁸ reported higher T2 values for the acetabular cartilage of asymptomatic volunteers compared to FAI patients. Ascani *et al.*²⁰ reported sensitivity, specificity and accuracy of 43%, 87% and 80% when using $T2 > 50$ ms as the threshold to detect severe (Outerbridge grade >2) cartilage damage, employing morphologic evaluation as the reference. In this work, to reduce the effect of inter-patient variability, we have defined the T2-index, a global cartilage measure that relies on the central region of the femoral cartilage as an internal reference for normalization, similar to what is done in standardized dGEMRIC.^{10,36}

Note that in the aforementioned studies, T2 was calculated by fitting MSE data to the theoretical exponential decay curve, which is prone to quantification errors that may in part account for the wide distribution of the reported T2 values. In this work, we employed the EMC algorithm for the quantification of T2 in the hip articular cartilage. The EMC algorithm has been validated in phantom studies²⁹ using single spin-echo acquisitions as the reference gold-standard. These showed 1% to 5% error across a range of T2 baselines and signal-to-noise ratio levels (10-100), and demonstrated T2 values stability across a range of scanners and parameter sets.

All patients in this study received an intravenous injection of gadopentetate dimeglumine for MR arthrography. Although this contrast agent can affect T2 relaxation time, the effect is small, particularly in comparison to the standard deviation of the measured T2 values, as well as in relation to their spatial variations across the cartilage.^{16,39} Therefore, we anticipate that the normalized T2-index would be effective also in the absence of contrast agent, although this hypothesis needs to be confirmed by future work.

The generality of our results is limited by the small group of 18 patients, all with surgically confirmed cartilage lesions, which might not represent a broad clinical population with FAI. The threshold T2-index >1 was robust enough to identify cartilage lesions in both segmentation sessions, despite moderate intraobserver repeatability. The latter is likely due to partial volume artifacts, given that at certain locations the ROIs were only 1 voxel thick. Future validation of the T2-index will require larger patient cohorts and would benefit from automated or assisted cartilage segmentation procedures.

The T2-index assumes that the central portion of the femoral cartilage is healthy, which was confirmed by the surgical reports of the patients in this study. While this is typical in early stages of FAI, the assumption makes the T2-index unsuitable in the case of FAI patients with more advanced cartilage degeneration⁴⁰ or injured ligamentum teres,⁴¹ as well as for other hip pathologies, for example,

dysplasia, where cartilage degeneration is more diffused. We investigated also a more generally applicable normalization strategy, obtained by dividing the mean T2 in the acetabular cartilage, where cartilage damage is expected to begin in FAI [1], by the mean T2 in the total cartilage (femoral and acetabular). This approach was proposed by Pollard *et al.*⁴² to normalize dGEMRIC measurements, who showed that it was not effective in identifying CAM-type FAI on individual patients. Our results suggest that it is a less effective normalized metric than the T2-index. In fact, we found that the average value in the ACT and ALL cartilage ROIs is similar (Table 1), which results in the normalized ACT/ALL index being symmetrically clustered around the value 1 (Figure 5a).

Rapid acquisitions with high-spatial resolution will be required in order to clinically translate T2-mapping for the evaluation of FAI patients. This could be achieved, for example, by combining the EMC technique with radial k-space sampling.²⁹ Another promising approach based on MR fingerprinting has been recently proposed for simultaneous mapping of T_1 and T2 on 6 radial hip sections in 7 minutes.⁴³ This method is based on principles different from the EMC algorithm, but it also relies on accurate modeling of the pulse sequence to extract the tissue parameters.

In conclusion, this preliminary validation study suggests that the T2-index is a promising biomarker for the detection of cartilage lesions in FAI. The T2-index could be combined with morphologic MRI and other quantitative biomarkers to improve preoperative cartilage assessment in FAI. This is especially critical in FAI, because joint-preserving surgeries have higher success rate when the hip cartilage is still intact or only minimally compromised.³

Appendix

This appendix contains a concise description of the EMC algorithm,^{29,33} covering data acquisition, preprocessing, and postprocessing.

Step 1: Data Acquisition

Experimental data are acquired using a multi-spin-echo (MSE) protocol, producing a time-series of T2-weighted DICOM (digital imaging and communications in medicine) images, corresponding to increasing echo times (TEs).

Step 2: Precalculation of the EMC Dictionary

Tracking the precise magnetization evolution during an MSE scan is achieved using offline simulations of the prospective pulse sequence. These simulations are based on time and space propagation of Bloch equations, and, for this work, they were programmed in-house in C++ and

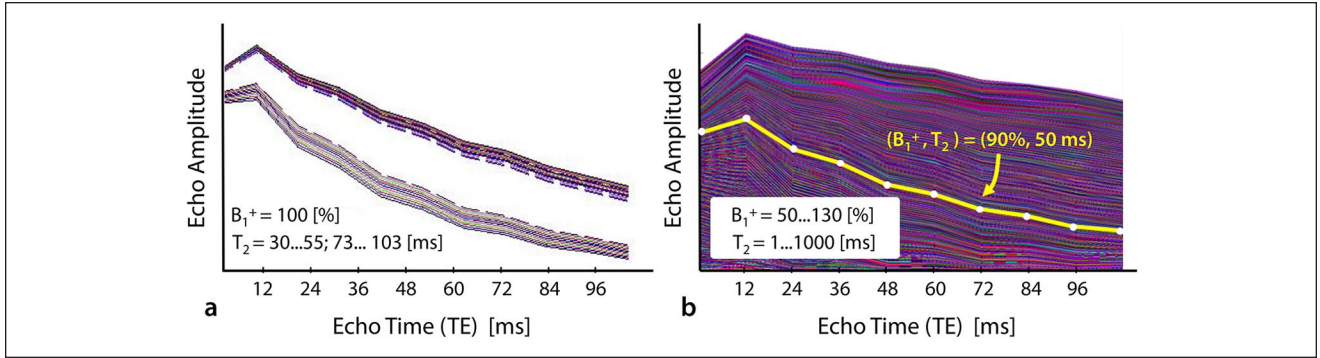

Figure 6. Two examples of simulated echo-modulation-curve (EMC) dictionaries for a multi-spin-echo protocol. (a) Simplified dictionary containing two ranges of consecutive T2 values. (b) Full dictionary, spanning T2 from 1 to 1000 ms and B_1^+ inhomogeneity scales from 50% to 130%. The yellow line denotes an experimentally acquired EMC for a representative voxel, which was matched to the dictionary of simulated EMCs producing a unique pair of (T_2, B_1^+) values.

Matlab.³² The exact pulse sequence scheme and the corresponding parameter values were obtained through simulation of the pulse sequence diagram extracted using the Siemens's POET sequence testing tool, which provides information regarding the amplitudes and timing of each radiofrequency (RF) and gradient pulse. The actual RF pulse shapes are read from the pulse sequence source code and imported into Matlab.

Although full volumetric simulations would have been ideal for EMC modeling, such simulations are not feasible due to their extreme computational intensity, and the extended runtimes that are needed in order to track a pool of $10^3 \dots 10^4$ spins in a high-resolution 4-dimensional space (x, y, z, t) . To facilitate the process, reduced 1-dimensional imaging simulations are carried out solely along the slice (z) dimension.²⁹ The internal resolution of these simulations is set to at least 140 μs in order to account for intravoxel dephasing effects, while the temporal resolution is matched to the one used in the actual MSE experiment.

Each run of the simulation generates a single echo-modulation-curve (EMC), designating the intensity of consecutive echoes along the MSE echo train for a given parameter set. A dictionary of simulated EMCs is thus constructed by repeating the simulations for a range of $T_2 = 1 \dots 1000$ ms, and transmit field (B_1^+) inhomogeneity scales of 50% and 130%, where a value of 100% corresponds to a perfectly homogeneous B_1^+ field (Fig. 6). The total simulation time typically ranges between 3 and 4 hours on a quad core desktop PC, but depends on the echo train length and number of T2 and B_1^+ values simulated.

Step 3: Generation of T2, B_1^+ , and Proton Density (PD) Maps

Quantitative T2 values are extracted on a voxel-by-voxel basis from the MSE series of DICOM images by matching

the experimental echo modulation curve to the precalculated dictionary of simulated EMCs. The matching is done by calculating the L2 norm of the difference between the experimental and simulated EMCs, and choosing the EMC yielding the minimal norm. This minimization procedure is implemented using an exhaustive search over the entire database, taking about 10 to 20 seconds per slice, depending on the matrix size. Following this procedure, a unique pair of (T_2, B_1^+) values is assigned to each voxel, yielding a T2 parametric map. Finally, proton density maps are calculated by extrapolating the intensity of each voxel in the image from the first echo-time ($t = TE$) to the time point $t = 0$ using the fitted T2 map (Fig. 6).

Acknowledgments and Funding

The author(s) disclosed receipt of the following financial support for the research, authorship, and/or publication of this article: This work was supported in part by the research grants NIH/NIAMS R01 AR070297, NIH/NIBIB R21 EB020096, and was performed under the rubric of the Center for Advanced Imaging Innovation and Research (CAI²R, www.cai2r.net), a NIBIB Biomedical Technology Resource Center (NIH P41 EB017183).

Declaration of Conflicting Interests

The author(s) declared the following potential conflicts of interest with respect to the research, authorship, and/or publication of this article: TY has received consulting fees from Arthrex and Smith and Nephew. DKS has received royalties from GE Healthcare and Bruker Biospin. All other authors have no conflicts of interest to declare.

Ethical Approval

All procedures performed in studies involving human participants were in accordance with the ethical standards of the institutional and/or national research committee and with the 1964 Helsinki declaration and its later amendments or comparable ethical standards.


Informed Consent

This retrospective study was approved by the Institutional Review Board. This article does not contain identifiable patient data.

Trial Registration

Not applicable.

ORCID iD

Riccardo Lattanzi  <https://orcid.org/0000-0002-8240-5903>

References

1. Beck M, Kalhor M, Leunig M, Ganz R. Hip morphology influences the pattern of damage to the acetabular cartilage: femoroacetabular impingement as a cause of early osteoarthritis of the hip. *J Bone Joint Surg Br.* 2005;87(7):1012-18.
2. Tannast M, Goricki D, Beck M, Murphy SB, Siebenrock KA. Hip damage occurs at the zone of femoroacetabular impingement. *Clin Orthop Relat Res.* 2008;466(2):273-80.
3. Beck M, Leunig M, Parvizi J, Boutier V, Wyss D, Ganz R. Anterior femoroacetabular impingement: part II. Midterm results of surgical treatment. *Clin Orthop Relat Res.* 2004;(418):67-73.
4. Ganz R, Parvizi J, Beck M, Leunig M, Nötzli H, Siebenrock KA. Femoroacetabular impingement: a cause for osteoarthritis of the hip. *Clin Orthop Relat Res.* 2003;(417):112-20.
5. McCarthy JC, Noble PC, Schuck MR, Wright J, Lee J, The Otto E. Aufranc Award: the role of labral lesions to development of early degenerative hip disease. *Clin Orthop Relat Res.* 2001;(393):25-37.
6. Petchprapa CN, Rybak LD, Dunham KS, Lattanzi R, Recht MP. Labral and cartilage abnormalities in young patients with hip pain: accuracy of 3-Tesla indirect MR arthrography. *Skeletal Radiol.* 2015;44(1):97-105. doi:10.1007/s00256-014-2013-4
7. Schmid MR, Notzli HP, Zanetti M, Wyss TF, Hodler J. Cartilage lesions in the hip: diagnostic effectiveness of MR arthrography. *Radiology.* 2003;226(2):382-6.
8. Bittersohl B, Steppacher S, Haamberg T, Kim YJ, Werlen S, Beck M, *et al.* Cartilage damage in femoroacetabular impingement (FAI): preliminary results on comparison of standard diagnostic vs delayed gadolinium-enhanced magnetic resonance imaging of cartilage (dGEMRIC). *Osteoarthritis Cartilage.* 2009;17(10):1297-306.
9. Domayer SE, Mamisch TC, Kress I, Chan J, Kim YJ. Radial dGEMRIC in developmental dysplasia of the hip and in femoroacetabular impingement: preliminary results. *Osteoarthritis Cartilage.* 2010;18(11):1421-8.
10. Lattanzi R, Petchprapa C, Ascani D, Babb JS, Chu D, Davidovitch RI, *et al.* Detection of cartilage damage in femoroacetabular impingement with standardized dGEMRIC at 3 T. *Osteoarthritis Cartilage.* 2014;22(3):447-56. doi:10.1016/j.joca.2013.12.022
11. Nishioka H, Hirose J, Okamoto N, Okada T, Oka K, Taniwaki T, *et al.* Evaluation of the relationship between T1rho and T2 values and patella cartilage degeneration in patients of the same age group. *Eur J Radiol.* 2015;84:463-8. doi:10.1016/j.ejrad.2014.11.015
12. Rakhra KS, Lattanzio PJ, Cárdenas-Blanco A, Cameron IG, Beaulé PE. Can T1-rho MRI detect acetabular cartilage degeneration in femoroacetabular impingement? A pilot study. *J Bone Joint Surg Br.* 2012;94:1187-92. doi:10.1302/0301-620X.94B9.29981
13. Wyatt CR, Kumar D, Subburaj K, Lian T, Narayanan D, Li X, *et al.* Quantitative T1ρ/T2 imaging of hip cartilage at 3 tesla in patients with osteoarthritis and femoroacetabular impingement. Poster presented at: Osteoarthritis Research Society Annual Meeting; 2013 January 26-29; San Antonio, TX. Poster no. 1753.
14. Apprich S, Mamisch TC, Welsch GH, Bonel H, Siebenrock KA, Kim YJ, *et al.* Evaluation of articular cartilage in patients with femoroacetabular impingement (FAI) using T2* mapping at different time points at 3.0 tesla MRI: a feasibility study. *Skeletal Radiol.* 2012;41(8):987-95.
15. Bittersohl B, Miese FR, Hosalkar HS, Herten M, Antoch G, Krauspe R, *et al.* T2 mapping of hip joint cartilage in various histological grades of degeneration. *Osteoarthritis Cartilage.* 2012;20(7):653-60. doi:10.1016/j.joca.2012.03.011
16. Lazik-Palm A, Kraff O, Geis C, Johst S, Goebel J, Ladd ME, *et al.* Morphological imaging and T2 and T2* mapping of hip cartilage at 7 tesla MRI under the influence of intravenous gadolinium. *Eur Radiol.* 2016;26(11):3923-31.
17. Mosher TJ, Dardzinski BJ. Cartilage MRI T2 relaxation time mapping: overview and applications. *Semin Musculoskelet Radiol.* 2004;8(4):355-68.
18. Nishii T, Shiomi T, Tanaka H, Yamazaki Y, Murase K, Sugano N. Loaded cartilage T2 mapping in patients with hip dysplasia. *Radiology.* 2010;256(3):955-65. doi:10.1148/radiol.10091928
19. Watanabe A, Boesch C, Siebenrock K, Obata T, Anderson SE. T2 mapping of hip articular cartilage in healthy volunteers at 3T: a study of topographic variation. *J Magn Reson Imaging.* 2007;26(1):165-71.
20. Ascani D, Petchprapa C, Babb JS, Recht M, Lattanzi R. Detection and staging of acetabular cartilage damage in femoroacetabular impingement using dGEMRIC and T2 mapping. Paper presented at: 21st Scientific Meeting of the International Society for Magnetic Resonance in Medicine (ISMRM); 2013 April 20-26; Salt Lake City. Abstract #0634.
21. Weigel M. Extended phase graphs: dephasing, RF pulses, and echoes—pure and simple. *J Magn Reson Imaging.* 2015;41:266-295. doi:10.1002/jmri.24619
22. Lebel RM, Wilman AH. Transverse relaxometry with stimulated echo compensation. *Magn Reson Med.* 2010;64(4):1005-14. doi:10.1002/mrm.22487
23. Prasloski T, Madler B, Xiang QS, MacKay A, Jones C. Applications of stimulated echo correction to multicomponent T2 analysis. *Magn Reson Med.* 2012;67(6):1803-14. doi:10.1002/mrm.23157
24. Huang C, Bilgin A, Barr T, Altbach MI. T2 relaxometry with indirect echo compensation from highly undersampled data. *Magn Reson Med.* 2013;70(4):1026-37. doi:10.1002/mrm.24540

25. Sussman MS, Vidarsson L, Pauly JM, Cheng HL. A technique for rapid single-echo spin-echo T2 mapping. *Magn Reson Med.* 2010;64:536-45. doi:10.1002/mrm.22454
26. Deoni SC, Rutt BK, Peters TM. Rapid combined T1 and T2 mapping using gradient recalled acquisition in the steady state. *Magn Reson Med.* 2003;49(3):515-26.
27. Warntjes JB, Dahlqvist O, Lundberg P. Novel method for rapid, simultaneous T1, T2, and proton density quantification. *Magn Reson Med.* 2007;57(3):528-37.
28. Ma D, Gulani V, Seiberlich N, Liu K, Sunshine JL, Duerk JL, *et al.* Magnetic resonance fingerprinting. *Nature.* 2013;495(7440):187-92. doi:10.1038/nature11971
29. Ben-Eliezer N, Sodickson DK, Block KT. Rapid and accurate T2 mapping from multi-spin-echo data using Bloch-simulation-based reconstruction. *Magn Reson Med.* 2015;73(2):809-17. doi:10.1002/mrm.25156
30. Jiang Y, Ma D, Keenan KE, Stupic KF, Gulani V, Griswold MA. Repeatability of magnetic resonance fingerprinting T(1) and T(2) estimates assessed using the ISMRM/NIST MRI system phantom. *Magn Reson Med.* 2017;78(4):1452-7. doi:10.1002/mrm.26509
31. Petchprapa CN, Dunham KS, Lattanzi R, Recht MP. Demystifying radial imaging of the hip. *Radiographics.* 2013;33(3):E97-E112. doi:10.1148/rg.333125030
32. Philippon MJ, Michalski MP, Campbell KJ, Goldsmith MT, Devitt BM, Wijdicks CA, *et al.* An anatomical study of the acetabulum with clinical applications to hip arthroscopy. *J Bone Joint Surg Am.* 2014;96(20):1673-82. doi:10.2106/JBJS.M.01502
33. Ben-Eliezer N. EMC based T2-mapping package. Available from: <http://cai2r.net/resources/software/emc-based-t2-mapping-package>
34. Mikheev AV, Rusinek H. FireVoxel. Available from: <https://wp.nyu.edu/firevoxel/>
35. Chauvenet W. A manual of spherical and practical astronomy. Philadelphia: JB Lippincott Company; 1891.
36. Lattanzi R, Petchprapa C, Glaser C, Dunham K, Mikheev AV, Krigel A, *et al.* A new method to analyze dGEMRIC measurements in femoroacetabular impingement: preliminary validation against arthroscopic findings. *Osteoarthritis Cartilage.* 2012;20(10):1127-33. doi:10.1016/j.joca.2012.06.012
37. Bland JM, Altman DG. Applying the right statistics: analyses of measurement studies. *Ultrasound Obstet Gynecol.* 2003;22(1):85-93. doi:10.1002/uog.122
38. Ferro FP, Ho CP, Dornan GJ, Surowiec RK, Philippon MJ. Comparison of T2 values in the lateral and medial portions of the weight-bearing cartilage of the hip for patients with symptomatic femoroacetabular impingement and asymptomatic volunteers. *Arthroscopy.* 2015;31(8):1497-506. doi:10.1016/j.arthro.2015.02.045
39. Kurkijarvi JE, Nissi MJ, Rieppo J, Töyräs J, Kiviranta I, Nieminen MT, *et al.* The zonal architecture of human articular cartilage described by T2 relaxation time in the presence of Gd-DTPA2. *Magn Reson Imaging.* 2008;26(5):602-7.
40. Kaya M, Suzuki T, Emori M, Yamashita T. Hip morphology influences the pattern of articular cartilage damage. *Knee Surg Sports Traumatol Arthrosc.* 2016;24(6):2016-23. doi:10.1007/s00167-014-3297-6
41. Kaya M, Suzuki T, Minowa T, Yamashita T. Ligamentum teres injury is associated with the articular damage pattern in patients with femoroacetabular impingement. *Arthroscopy.* 2014;30(12):1582-7. doi:10.1016/j.arthro.2014.06.013
42. Pollard TC, McNally EG, Wilson DC, Wilson DR, Mädler B, Watson M, *et al.* Localized cartilage assessment with three-dimensional dGEMRIC in asymptomatic hips with normal morphology and cam deformity. *J Bone Joint Surg Am.* 2010;92(15):2557-69. doi:10.2106/JBJS.I.01200
43. Cloos M, Asslaender J, Abbas B, Fishbaugh J, Babb JS, Gerig G, *et al.* Rapid radial T₁ and T2 mapping of the hip articular cartilage with magnetic resonance fingerprinting. *J Magn Reson Imaging.* Epub 2018 December 24. doi:10.1002/jmri.26615